[Research Note]

First record of *Cyathostoma* (*Hovorkonema*) sp. (Nematoda: Syngamidae) from a red-crowned crane, *Grus japonensis*, in Kushiro, Hokkaido, Japan

Tomoo Yoshino^{1,2}, Hiroko Iima^{1,2}, Fumio Matsumoto¹ and Mitsuhiko Asakawa^{2,*}

A red-crowned crane, *Grus japonensis*, chick died on August 6, 2013, in Kushiro, Hokkaido, Japan. In the postmortem examination, 20 individual nematodes were found in the nasal cavity and anterior thoracic air sacs. The chick died from severe inflammation of the air sacs, granulomatous pneumonia, and esophageal strangulation, caused by a heavy nematode infection. The nematodes were identified as *Cyathostoma (Hovorkonema)* sp., based on their measurements and morphological characteristics. This is the first host record of these nematodes from *G. japonensis* and the first geographical record from Japan. Considering the life cycle, the chick was infected with the nematodes by ingestion of earthworms, because the chick had been given many earthworms as food from the parents. Nematol. Res. 49(1), 7–11. (2019)

Key words: air sac inflammation, esophageal strangulation, gapeworm, granulomatous pneumonia, paratenic host

The red-crowned crane, *Grus japonensis* (Moller, 1766), is an endangered waterfowl and is distributed in China, Russia, Korea, and Japan (Hokaido) (Masatomi, 2000). Several activities, such as artificial breeding, rescue, and postmortem, have been performed to conserve the crane at the Kushiro Zoo, since the zoo was established (Iima, 2016; Yoshino, 2017).

A female crane chick hatched at the Kushiro Zoo, Kushiro, Hokkaido, Japan, on July 4, 2013. Until about one week after hatching, the chick had grown steadily, but from a week old, it showed several symptoms, such as eyeball protrusion, an increased amount of eye mucus, a head swing, and neck tilt. Also from 12-days-old, the chick experienced symptoms, such as gloom and head shaking, and its growth seemed to be slow. About three weeks after hatching, it lost its voice, no longer took bait on its own, and would not eat any food provided by the parents. As the chick appeared to be debilitated, the chick was captured for treatment. However, the chick showed open breathing, severe head shaking, lethargy, pulmonary noise was heard when breathing, and bait was expectorated with her mouth wide open. Then, gradually the lethargy increased, such that the chick was unable to stand and developed head drooping, and the chick died on August 6. In the postmortem examination performed at the Kushiro Zoo, 20 individual nematodes were obtained from the nasal cavity and the intraclavicular and anterior thoracic air sacs. The collected nematode specimens were fixed in 70% ethanol, and the localized gross regions of the organs were fixed in a 15% formalin solution. The specimens were taken to the Wild Animal Medical Center of Rakuno Gakuen University for taxonomical and microscopic examination. The nematode specimens were cleared in a lacto-phenol solution. The organs were sectioned (4 or 5 μ m thickness), stained with Hematoxylin and Eosin (HE), and mounted using Canada balsam solution. Morphological and biometric data were recorded using a camera lucida (OLYMPUS DP20). The specimens have been deposited at the Kushiro Zoo (Postmortem No. 130807R330).

The chick was remarkably thin and had no subcutaneous fat. Several nematodes pierced the wall of the air sac and formed a granuloma; the esophageal wall adhered with the thickened air sac, and the esophagus was strangulated (Fig. 1). Histologically, severe inflammation, due to eggs and nematodes on the cervical, intraclavicular, and anterior thoracic air sacs, subacute granulomatous pneumonia, and emphysema centered on the eggs were observed (Fig. 2).

The nematodes obtained from the respiratory systems of the chick had the following morphological characteristics: the inner wall of the buccal capsule was smooth, and six teeth were arranged at the base; a buccal collar was absent; the cuticle was smooth; the males and females were separated; the males had strongyliform bursa and externo-dorsal rays that were markedly shorter than the medio-dorsal ray, without medial projection that did not extend beyond the margin of the bursa copulatrix; and the spicules were thin and equal. According to the criteria from Baruš *et al.* (1978) and Lichtenfels (1980), the nematodes were identified as *Cyathostoma* (*Hovorkonema*) sp. (Strongyloidea: Syngamidae). Their morphological characteristics and measurements are given in Fig. 3 and Table 1.

The syngamid nematodes are called gapeworms and

¹ Kushiro Zoo., Kushiro, Hokkaido 085-0201, Japan

² School of Veterinary Medicine, Rakuno Gakuen University. Ebetsu, Hokkaido 069-8501, Japan

^{*}Corresponding Author: e-mail: askam@rakuno.ac.jp

are well known as a pathogenic agent of wild and captive birds, and they can sometimes be a contributing cause of death. If hosts are infected with over 10 individuals of the nematodes, they produce a severe inflammatory response, especially, when worms embed and migrate within the walls of the digestive tract and ruffled feathers, leading to an inability to maintain body balance (Atkinson et al., 2009; Friend and Franson, 1999). Gapeworm infections are well known to occur in cranes, and they are also known for some fatal cases in chicks of other crane species (Carpenter and Derrickson, 1987; Gibson, 2007; Olsen and Langenberg, 1996; Spalding et al., 1996). In the present case, because the esophagus was strangled, it was thought that the chick could not swallow food, and it became severely thin and prostrated. Additionally, dyspnea and pulmonary noise occurred, due to parasitic nematode pneumonia and air sac inflammation. However, it showed several symptoms, such as eyeball protrusion, an increased amount of eye mucus, a head swing, and neck tilt, from 1 week of age,

suggesting that there was another pathogenic infection, in addition to the nematode infestation.

The nematodes belonged to the family Syngamidae Ryzhikov, 1967 (Nematoda: Chromadorea: Rhabditida: Strongylida: Strongyloidea); specifically, three genera, Syngamus Siebold, 1836, Boydinema Baruš & Tenora, 1972 and Cyathostoma Blanchard, 1849, have been recorded to cause bird infections (Lichitenfels, 1980). Hovorkonema Turemuratov, 1963 (nec. Jurášek, 1977) is classified as one of the subgenera of the genus Cyathostoma and has been known to infect several avian orders, mainly, Galliformes, Falconiformes, Strigiformes, and Anseriformes, that live in the Palearctic Region (Atkinson et al., 2009; Baruš et al., 1978; Krone et al., 2007). One of the species, Cyathostoma (Hovorkonema) variegatum (Creplin, 1849) Chapin, 1925, has been reported previously in many avian species, belonging to families of the Falconiformes, Strigiformes, Anseriformes, and Gruiformes, that live in

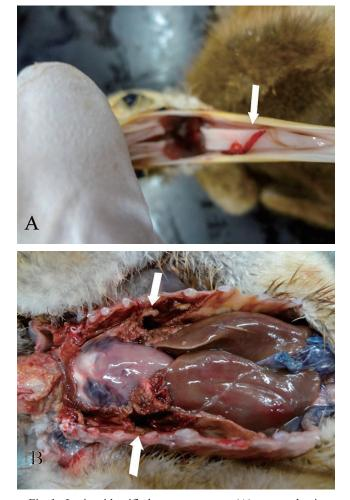

Fig. 1. Lesion identified at postmortem. (A) nematodes in the oral cavity (arrow), and (B) thickened air sacs (arrow).

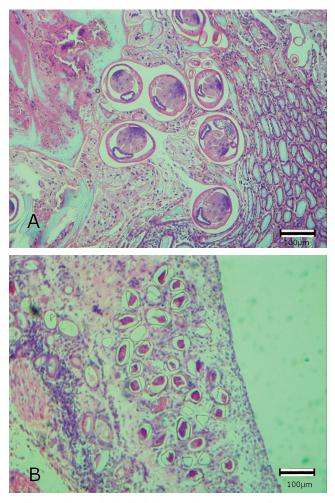

Fig. 2. Histopathological observation. (A) granulomatous pneumonia, with nematodes in the center, and (B) severe inflammation of the air sac, caused by nematode eggs.

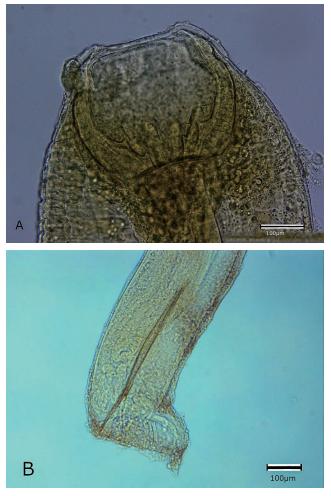

Fig. 3. *Cyathostoma (Hovorkonema)* sp. obtained from the red-crowned crane. (A) Buccal capsule of male, (B) posterior extremity and spicules of the male.

the regions of Europe, Asia, America, and Australia (Atkinson et al., 2009; Baruš et al., 1978; Carpenter and Derrickson, 1987; Gibson, 2007; Krone et al., 2007; Olsen and Langenberg, 1996; Spalding et al., 1996). For the Gruidae, three crane species, including the common crane, G. grus, sandhill crane, G. canadensis, and whooping crane, G. americana, have been recorded as the hosts of C. (H.) variegatum (Carpenter and Derrickson, 1987; Gibson, 2007; Kanarek et al., 2016; Krone et al., 2007; Olsen and Langenberg, 1996; Spalding et al., 1996); however, there are no records for infection by Cyathostoma (Hovorkonema) in G. japonensis. The present specimens were considered to be similar to C. (H.) variegatum, based on the morphological characteristics and measurements, but this could not be confirmed because the male specimens were immature.

Although four species of syngamid nematodes, namely, *Syngamus trachea* (Montagu, 1811) Siebold, 1836 (Host: Domestic chicken); *Syngamus* sp. (Host: Rhinoceros Auklet, *Cerorhinca monocerata*); *C.* (*Cyathostoma*) *lari* Blanchard, 1849 (Host: Grey Heron, *Ardea cinerea*, and Schrenk's Bittern, *Ixobrychus eurhythmus*); and *C.* (*C.*) *microspiculum* (Skrjabin, 1913) Turemuratov, 1963 (Host: Eurasian woodcock, *Scolopax rusticola*), have previously been reported from Japanese birds (Uchida *et al.*, 1991; Yokohata, 2002; Yoshino *et al.*, 2009), there has been no record of the subgenus *Hovorkonema* in wild or captive birds in Japan. For *G. japonensis*, a protozoan (*Eimeria* spp.), two trematodes (*Echinostoma gotoi* Ando and Ozaki, 1923 and *Apatemon*

Table 1. Bodey measurements for C. (H.) variegatum specimens collected from a red-crowned crane.

	Male		Female	
	Present specimens	C. (H.) variegatum	Present specimens	C. (H.) variegatum
	(<i>n</i> =2)	(Baruš et al. 1978)	(<i>n</i> =10)	(Baruš et al. 1978)
Body length	3.75, 7.14	9.5 - 10.7	8.16 - 19.19	25 - 40
Maximum body width	0.18, 0.39	0.32 - 0.33	0.62 - 0.83	0.62 - 0.83
External diameter of buccal capsule	0.07, 0.13	0.145 - 0.150	0.24 - 0.36	0.41 - 0.56
Internal diameter of buccal capsule	0.05, 0.1	0.099*	0.18 - 0.27	0.352 - 0.384
Depth of buccal capsule	0.05, 0.11	0.109 - 0.132	0.19 - 0.27	0.304 - 0.368
Length of esophagus	0.43, 0.58	0.65 - 0.78	0.78 - 0.91	1.12 - 1.15
Maximum width of esophagus	0.08, 0.1	0.14 - 0.16	0.14 - 0.16	0.272 - 0.304
Maximum width of bursa	0.29, 0.32	0.512	_	_
Maximum depth of bursa	0.14, 0.17	0.208	_	_
Length of ventral rays	0.07, 0.09	0.140 -0.165	_	_
Length of medio-lateral ray	0.10, 0.13	0.21 - 0.26	_	_
Length of externo-dorsal ray	0.13, 0.16	0.144 - 0.170	_	_
Length of medio-dorsal ray	0.20, 0.23	0.330 - 0.363	_	_
Spicules	0.46, 0.55	0.580 - 0.720	_	_
Egg size	_	_	0.071 - 0.079 x 0.037 - 0.044	0.073 - 0.083 x 0.052 - 0.056

Measurements are given as ranges (in mm).

* Variation is not given.

gracilis (Rudolphi, 1819) Szidat, 1928), and five nematodes (*Baruscapillaria* sp., *Contracaecum* sp., *Paracuaria adunca* (Creplin, 1846) Anderson and Wong, 1981, *Syncuaria* sp., and *Viktorocara* sp.) species have previously been recorded in Japan (Oshima *et al.*, 2014; Sarashina *et al.*, 2006; Yoshino *et al.*, 2015). Therefore, the present case is the first record of *Cyathostoma* (*Hovorkonema*) sp. from *G. japonensis* worldwide and the first geographical record from Japan.

It is well known that the genus Cyathostoma has a direct life cycle but sometimes uses earthworms as a paratenic host. In S. trachea, a closely related species, the eggs hatch on the ground and grow to infective larvae about one or two weeks after hatching. Then, they infest their final hosts or earthworms by ingestion of the infective larvae (L3) and are transferred from the host's digestive tract to the respiratory system and mature after about three weeks of infection in their final hosts (Anderson, 2000). The chick showed remarkable symptoms, such as a lost voice and difficulty swallowing, since three weeks of age. Assuming that the growth of the present species is the same or close to that of S. trachea, it is thought that the chick was infected by nematode larvae soon after her birth. Additionally, redcrowned cranes live in wetlands, and they feed on several items, such as crayfishes, snails, fishes, earthworms, insects, and plants (Masatomi, 2000; Kobayashi et al., 2002). In the present case, the parents brought many earthworms for their chick, so the chick's infection might have been the result of ingestion of a paratenic host (maybe earthworms) with infective larvae. Attention should be paid to the possibility that the nematode Cyathostoma (Hovorkonema) sp. causes epizootic infections among paratenic hosts (earthworms) and severe pathogenicity in final hosts, especially in zoos. Thus, a systematic epidemiological survey is required, not only for the healthcare of captive animals, but also for the conservation of wild cranes.

The present survey was supported in part by a Grantin-Aid (Nos. 18510205, 20380163) from the Ministry of Education, Culture, Sports, Science, and Technology of Japan.

LITERATURE CITED

- Anderson, R. C. (2000) Nematode parasite of vertebrates. Their development and transmission 2nd ed. CABI Publishing, Wallingford, 650 pp.
- Asakawa, M., Nakamura, S. and Brazil, M. A. (2002) An overview of infectious and parasitic diseases in

relation to the conservation biology of the Japanese avifauna. Journal of the Yamashina Institute for Ornithology 34, 200–221.

- Atkinson, C. T., Thomas, N. J. and Hunter, D. B. (2009) Parasitic Diseases of Wild Birds. Wiley, Hoboken, 595 pp.
- Baruš, V., Sergejeva, T. P, Sonin, M. D. and Ryzhikov, K. M. (1978) Helminths of fish eating birds of the palaearctic region. I. Nematoda. Publishing House of the Czechoslovak Academy of Sciences, Prague, 318 pp.
- Carpenter, J. W. and Derrickson, S. R. (1987) Infectious and parasitic diseases of cranes: principles of treatment and prevention. In: Proceedings of the 1993 International Crane Workshop. (Archibald, G. W. and Pasquier., R. F., eds.), in Baraboo, Wisconsin, International Crane Foundation, 539–553.
- Friend, M. and Franson, J. C. (1999) Field Manual of Wildlife Diseases. USGS, Washington, 426 pp.
- Gibson, M. (2007) Cranes. In: Hand-Rearing Birds. (Gage, L. J. and, Duerr, R. S., eds.), Blackwell Publishing, Oxford, 221–232.
- Iima, H. (2016) Rescue of wild red-crowned cranes at Kushiro Zoo (Hokkaido, Japan). Japanese Journal of Zoo and Wildlife Medicine 21, 121–129 (in Japanese with English summary).
- Kanarek, G., Zalesny, G., Sitko, J. and Blanco, A. I. (2016) Taxonomic status of *Cyathostoma* nematodes (Nematoda: Syngamidae) parasitizing respiratory tracts of birds of prey and owls in Europe and North America: how many species are there? Helminthologia 53, 47–54.
- Kobayashi, S., Masatomi, H. and Koga, K. (2002) What are the diets of Tancho *Grus japonensis*? Bulletin of the Akan International Crane Center 2, 3–21. (in Japanese with English summary)
- Krone, O., Friedrich, D. and Honisch, M. (2007) Specific status and pathogenicity of syngamid nematodes in bird species (Ciconiformes, Falconiformes, Gruiformes) from Germany. Journal of Helminthology 81, 67–73.
- Lichtenfels, J. R. (1980) Keys to the genera of the superfamily Strongyloidea. CIH Keys to the Nematode Parasites of Vertebrates. No. 7. CAB, Farnham Royal, 41 pp.
- Masatomi, H. (2000) The all of the Tancho. Hokkaido Press Inc, Sapporo, 327 pp.
- Olsen, G. H. and Langenberg, J. A. (1996) A veterinary techniques for rearing crane chicks. In: Cranes: Their Biology, Husbandry, and Conservation. (Ellis, D. H.,

Gee, G. F., Mirande, C. M. eds.), Hancock House Publishers, USA, 95–104.

- Oshima, Y., Yoshino, T., Mizuo, A., Shimura, R., Iima, H., Uebayashi, A., Osa, Y., Onuma, M., Murata, K. and Asakawa, M. (2014) A helminthological survey on Tancho, *Grus japonensis*, in Hokkaido, Japan. Japanese Journal of Zoo and Wildlife Medicine 19, 31–35.
- Sarashina, T., Uzuka, Y., Tanabe, S., Oku, Y., Watanabe, Y., Kurosawa, N., and Nishimura, M. (2006) Survey of coccidial oocysts and parasite eggs in feces of free-ranging *Grus japonensis*. Journal of Veterinary Medical Science 68, 873–875.
- Spalding, M. G., Kinsella, J. M., Nesbitt, S. A., Folk, M. J. and Foster, G. W. (1996) Helminth and arthropod parasites of experimentally introduced whooping cranes in Florida. Journal of Wildlife Diseases 32, 44–50.
- Uchida, A., Uchida, K., Itagaki, H. and Kamegai, S.

(1991) Check list of helminth parasites of Japanese birds. Japanese Journal of Parasitology 40, 7–85.

- Yokohata, Y. (2002) Preliminary report on the parasitic helminth fauna of seabirds killed in the "Nakhodka" oil spill. Japanese Journal of Benthology 57, 90–94. (in Japanese, with English summary)
- Yoshino, T. (2017) How should we connect the freezer and field? –Utilization of carcasses and conservation of the Red-crowned Crane in Kushiro Zoo–. Japanese Journal of Zoo and Wildlife Medicine 22, 9–14. (in Japanese with English summary)
- Yoshino, T., Nakamura, S., Endoh, D., Onuma, M., Osa, Y., Teraoka, H., Kuwana, T. and Asakawa, M. (2009) A helminthological survey of four families of waterfowl (Ardeidae, Rallidae, Scolopacidae and Phalaropodidae) from Hokkaido, Japan. Journal of the Yamashina Institute for Ornithology 41, 42–54.

Received: July 11, 2018

タンチョウ Grus japonensis から得られた Cyathostoma (Hovorkonema) sp. (線虫綱:開嘴虫科)の初記録

吉野智生・飯間裕子・松本文雄・浅川満彦 ………… 7

2013年8月6日に死亡したタンチョウのヒナを剖検した ところ、鼻腔内と前胸および叉骨間気嚢から20個体の線虫 が検出された。形態学的に検討した結果、円虫上科開嘴虫 科の Cyathostoma 属 Hovorkonema 亜属の一種であった。 種名決定は保留されたが、タンチョウを宿主とした Cyathostoma 属線虫の報告は初であり、同時に、この属線 虫の国内初となった。本属線虫はミミズを待機宿主として 利用することが知られ、この個体は親からミミズを盛んに 給餌されていたため、幼虫を含んだミミズを採食して感染 したと考えられた。

キーワード:気嚢炎、食道絞扼、開嘴虫科線虫、肉芽腫性 肺炎、待機宿主